

Dyshidrotic Eczema

Alexander K. C. Leung^{1*}, Benjamin Barankin², and Kam Lun Hon³

¹*Clinical Professor of Pediatrics, University of Calgary, Pediatric Consultant, Alberta Children's Hospital*

²*Medical Director and Founder, Toronto Dermatology Centre*

³*Professor of Pediatrics, Chinese University of Hong Kong*

***Corresponding author:** Alexander K. C. Leung, MBBS, FRCPC, FRCP (UK & IreI), FRCPCH, FAAP, Clinical Professor of Pediatrics, University of Calgary, Pediatric Consultant, Alberta Children's Hospital, Canada, Tel: (403) 230-3322; Fax: (403) 230-3322; E-mail: aleung@ucalgary.ca

Received Date: 14th August 2014

Accepted Date: 10th September 2014

Published Date: 16th September 2014

Citation: Leung AK, Barankin B, Hon KL (2014) Dyshidrotic Eczema. Enliven: Pediatr Neonatol Biol 1(1): 002.

Copyright: © 2014 Dr. Alexander K. C. Leung. This is an Open Access article published and distributed under the terms of the Creative Commons Attribution License, which permits unrestricted use, distribution and reproduction in any medium, provided the original author and source are credited.

Abstract

Dyshidrotic eczema, also known as dyshidrotic dermatitis or pompholyx, is characterized by pruritic, tense, deep-seated vesicles mainly on the palms and lateral surfaces of the fingers. In the chronic phase, scaling, desquamation, fissuring, and, sometimes, lichenification may be seen. The peak age of onset is between 20 and 30 years of age. The sex incidence is approximately equal. Most cases are idiopathic. Predisposing factors include atopy, contact allergens, contact irritants, dermatophyte infection, allergy to ingested metal, hyperhidrosis, prolonged use of protective gloves, intravenous immunoglobulin, psychological stress, and smoking. Although the disease is benign, it tends to run a chronic and relapsing course. Successful treatment requires a systemic multipronged approach that consists of avoidance of triggering factors, optimal skin care, pharmacotherapy during acute exacerbations, and education of patients/caregivers. Ultrapotent topical corticosteroids are the mainstay of pharmacotherapy.

Keywords

Dyshidrotic eczema; Dyshidrotic dermatitis; Pompholyx; Pruritic vesicles; Palms; Fingers; Relapsing; Corticosteroids

Introduction

Dyshidrotic eczema, also known as dyshidrotic dermatitis or pompholyx, is characterized by pruritic, tense, deep-seated vesicles mainly on the palms and lateral surfaces of the fingers [1]. The term "dyshidrosis" (Greek, *hidrosis* meaning sweat) was coined by Fox in 1873 to describe a blistering disease of the palms and soles, presumably due to a disorder of the sweat glands [2]. The term "dyshidrosis" is a misnomer as it is now recognized that the condition has nothing to do with dysfunction of the sweat glands.

Epidemiology

The prevalence of hand dermatitis varies from 2 to 8.9% of the general population [3]. Dyshidrotic eczema accounts for 5 to 20% of all cases of hand dermatitis [4,5]. In one population study, the one-year prevalence of dyshidrotic eczema was estimated to be 0.5% [6]. Although dyshidrotic eczema occurs worldwide, it is less common among Asians [7,8]. The condition is more common in hot weather [9]. The peak age of onset is between 20 and 30 years of age [3]. Onset before 10 years of age is unusual [5]. The sex incidence is approximately equal [5].

Etiology and Pathogenesis

The exact etiology is not known. Most cases are idiopathic. Factors that may predispose to the development of dyshidrotic eczema in a susceptible individual include atopy, contact allergens, contact irritants, dermatophyte infection, allergy to ingested metal (in particular, nickel and cobalt), hyperhidrosis, prolonged use of protective gloves, intravenous immunoglobulin, psychological stress, and smoking [4,8,10-12]. Most cases are sporadic. Rarely, an autosomal dominant mode of inheritance has been described [5]. A gene locus on chromosome 18q22.1-18q22.3 was identified in a large Chinese family with 14 affected individuals through 4 generations [5].

Histopathology

In the acute phase, histologic features include intraepidermal spongiosis with vesicle formation and a superficial perivascular inflammatory infiltrate composed mainly of lymphocytes and histiocytes [3,4,11,12]. In the more chronic phase, there are multiple foci of parakeratosis, acanthosis, irregular epidermal hyperplasia with minimal or absent spongiosis [3,4,12]. The epidermis is thick and the overlying horny layer is even thicker [8].

Clinical Manifestations

Clinically, acute dyshidrotic eczema presents with a sudden outbreak of deep-seated "tapioca-like" vesicles and, less commonly, bullae that affect primarily the palms and lateral surfaces of the fingers [1,9]. The eruption may also occur on the soles of the feet. In approximately 80% of cases, only the hands are affected [4]. The eruption is usually symmetrical and pruritic [1]. Some patients experience pain and/or a burning sensation [1]. In the chronic phase, scaling, desquamation, fissuring, and, sometimes, lichenification may be seen [1]. The condition is typically recurrent and both the acute and chronic phases can coexist (Figure 1).



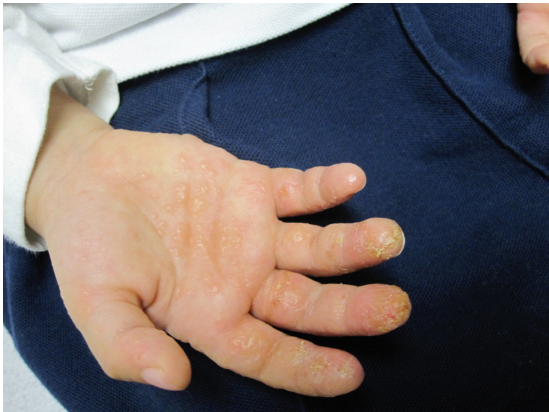

Figure 1: A 3-year-old girl with dyshidrotic eczema presenting with vesicles on the palms and scaling patches with crusts and fissures on the fingers.

Diagnosis and Differential Diagnosis

The diagnosis is mainly clinical based on a detailed history and the appearance of the rash. Differential diagnosis includes allergic contact dermatitis (can be determined by patch testing to various contactants), irritant contact dermatitis (typically over-washing, using harsh soaps and/or insufficient moisturizing), and atopic hand dermatitis (typically a family or personal history of eczema, asthma, and/or hay fever) most commonly; much less commonly, the differential would include epidermolysis bullosa simplex, bullous impetigo, herpes infection, id reaction, linear IgA disease, dyshidrotic tinea, dyshidrosiform pemphigoid, pemphigus vulgaris, fixed drug eruption, acropustulosis of infancy, hand-foot-mouth disease, pustular psoriasis, palmoplantar pustulosis, secondary syphilis, and acrodermatitis enteropathica [8,12].

Complications

Dyshidrotic eczema has a significant negative impact on the quality of life due to the severe pruritus [5,9]. Secondary bacterial infection, especially with *Staphylococcus aureus*, is not uncommon [4]. Nail dystrophy may result if the nail matrix is affected [4].

Prognosis

Although the disease is benign, it tends to run a chronic and relapsing course [3]. The condition tends to be less severe and recurs less often with age [4]. Most patients eventually outgrow the condition [4].

Management

Dyshidrotic eczema is often difficult to treat, possibly because of the thick epidermis with a compact stratum corneum and richness of the sweat glands of the affected skin. Successful treatment requires a systemic multipronged approach that consists of avoidance of triggering factors, optimal skin care, pharmacotherapy during acute exacerbations, and education of patients/caregivers.

Soaps and detergents should be avoided as much as possible [13]. The hands should be washed with lukewarm (not hot) water and soap free cleansers. Emotional stress often exacerbates the skin lesions of atopic dermatitis. If avoidance is not possible, coping mechanisms should be tried [13].

Hydration of the skin helps to improve the dryness and pruritus and restore the disturbed skin's barrier function. As such, hydration of the skin is of paramount importance both in the prevention and management of dyshidrotic eczema. A moisturizer or emollient should be applied as soon as possible after hand-washing to prevent evaporation of water and to keep the skin soft and flexible. In general, ointments are most effective but messy; creams are often better tolerated. The type of moisturizer or emollient should be tailored to the individual skin conditions as well as the child's needs and preferences [13].

Ultrapotent topical corticosteroids are the mainstay of therapy. Topical corticosteroids should not be applied more than twice a day; frequent use does not improve efficacy and increase the risk of side effects [14]. Topical immunomodulators such as tacrolimus and pimecrolimus are not as fast or effective as ultrapotent topical corticosteroids in the treatment of this skin condition, although they can be considered in the maintenance phase of treatment [4]. Both topical steroids and immunomodulators are commonly and safely used in children [4]. Systemic corticosteroids should be reserved for recalcitrant cases and used for the shortest time possible (typically 1 week or so) while awaiting response to other therapies. Other immunosuppressants such as cyclosporine, azathioprine, and methotrexate have occasionally been used for recalcitrant and severe cases unresponsive to the above measures, but with variable success, and typically not in children [8]. These immunosuppressants all have potential adverse effects, requiring careful monitoring and restricting their clinical usefulness [13]. Psoralen plus ultraviolet A (PUVA), UVA1 and UVB have been shown to be effective and may be considered in the treatment of refractory cases in older children [8]. Narrow-band UVB is most commonly used. More recently, oral alitretinoin has been shown to be effective for recurrent and refractory cases of this condition in adults. The response rate is approximately 50% [15].

Intradermal botulinum toxin A has also been tried with some success in patients with concomitant hyperhidrosis [16]. The medication has potent antihidrotic activity [16]. Since hyperhidrosis is an aggravating factor, treatment of hyperhidrosis may lead to regression of the disorder. The drawback is the need for repeated injections approximately every 6 months. This is rarely used in children because of the pain involved.

Although pruritus in dyshidrotic eczema does not appear to be mediated by histamine release, oral antihistamines can provide symptomatic relief because of their sedative properties and may be effective for intense pruritus refractory to moisturizers and conservative measures. Of the H₁ antihistamines, hydroxyzine is more effective than diphenhydramine and cyproheptadine [13].

Patient/caregivers education and support are vital in the management of dyshidrotic eczema. Misinformation may be detrimental to disease control. Steroid fear or phobia among patients/caregivers is common and is a significant factor in suboptimal use or non-compliance to treatment [17]. Poor compliance is a major reason for treatment failure. Patients and caregivers should be reassured that topical corticosteroids are safe and effective with their sensible use and they remain first-line treatment for acute flares [17].

Reference

- Brazzelli V, Grassi S, Savasta S, Ruffinazzi G, Carugno A, et al. (2014) Pompholyx of the hands after intravenous immunoglobulin therapy for clinically isolated syndrome: a paediatric case. *Int J Immunopathol Pharmacol* 27: 127-130.
- Fox T (1873) Clinical lecture on Dyshidrosis: an undescribed eruption. *Br Med J* 2: 365-366.
- Nezafati KA, Cruz P (2014) Dyshidrotic dermatitis. In: Heyman WR, Anderson BE, Hivnor C, et al, eds. *Clinical Decision Support: Dermatology*. Wilmington, Delaware: Decision Support in Medicine, LLC, electronic database.
- Adams DR, Marks JG (2014) Acute palmar/plantar eczema (dyshidrotic eczema). In: Post TW, ed. *Up To Date*. Waltham, MA.
- Chen JJ, Liang YH, Zhou FS, Yang S, Wang J, et al. (2006) The gene for a rare autosomal dominant form of pompholyx maps to chromosome 18q22.1-18q22.3. *J Invest Dermatol* 126: 300-304.
- Meding B, Swanbeck G (1989) Epidemiology of different types of hand eczema in an industrial city. *Acta Derm Venereol* 69: 227-233.
- Lee CS, Lim HW (2003) Cutaneous diseases in Asians. *Dermatol Clin* 21: 668-677.
- Wollina U (2010) Pompholyx: a review of clinical features, differential diagnosis, and management. *Am J Clin Dermatol* 11: 305-314.
- Abreu-Velez AM, Pinto FJ Jr, Howard MS (2009) Dyshidrotic eczema: relevance to the immune response in situ. *N Am J Med Sci* 1: 117-120.
- Markantoni V, Kouris A, Armyra K, Vavouli C, Kontochristopoulos G (2014) Remarkable improvement of relapsing dyshidrotic eczema after treatment of coexistent hyperhidrosis with oxybutynin. *Dermatol Ther* Doi: 10.1111/dth. 12514.
- Shiraishi T, Yamamoto T (2013) Severe dyshidrotic eczema after intravenous immunoglobulin therapy for Kawasaki syndrome. *Pediatr Dermatol* 30: e30-e31.
- Yoon SY, Park HS, Lee JH, Cho S (2013) Histological and differentiation between palmar/plantar pustulosis and pompholyx. *J Eur Acad Dermatol Venereol* 27: 889-893.
- Leung AK, Hon KL (2011) *Atopic Dermatitis: A Review for the Primary Care Physician*. New York: Nova Science Publishers 1-113.
- Baumer JH (2008) Atopic eczema in children, NICE. *Arch Dis Child Educ Pract Ed* 93: 93-97.
- Ruzicka T, Lynde CW, Jemec GB, Diepgen T, Berth-Jones J, et al. (2008) Efficacy and safety of oral alitretinoin (9-cis retinoic acid) in patients with severe chronic hand eczema refractory to topical corticosteroids: results of a randomized, double-blind, placebo-controlled, multicentre trial. *Br J Dermatol* 158: 808-817.
- Kontochritopoulos G, Gregoriou S, Agiasofitou G, Nikolakis G, Rigopoulos D, et al. (2007) Regression of relapsing dyshidrotic eczema after treatment of concomitant hyperhidrosis with botulinum toxin-A. *Dermatol Surg* 33:1289-1290.
- Hon KL, Kam WY, Leung TF, Lam MC, Wong KY, et al. (2006) Steroid fears in children with eczema. *Acta Paediatr* 95: 1451-1455.

Submit your manuscript at
<http://enlivenarchive.org/submit-manuscript.php>
 New initiative of Enliven Archive

Apart from providing HTML, PDF versions; we also provide **video version** and deposit the videos in about 15 freely accessible social network sites that promote videos which in turn will aid in rapid circulation of articles published with us.